



PATIENT
Mosley Andrukonis

SPECIES
Canine

BREED
Golden Retriever

SEX
Male Neutered

AGE
2 years

WEIGHT
72.6lbs

INTERPRETED BY
Maggie Machen
Lamy, DVM
DACVIM (Cardiology)

IMAGING PERFORMED BY
Pamela Harrigan,
RDCS

HOSPITAL NAME
Mass Veterinary Services

REFERRING VET
Dr. Masloski

INVOICE
28855

DATE
2/8/23

PRESENTING CLINICAL SIGNS

History: Mosley is referred to evaluate a heart murmur. Presently, he is eating well with normal activity level. On exam: NSR, grade III/VI murmur with PMI left apical area, PSS, lung fields clear, mm pink, moist, CRT<2. BP: 110-120mmHg. *Sedated with propofol for study.

ECHOCARDIOGRAM FINDINGS

2D, m-mode, color flow and Doppler imaging is available.

Left ventricle: The LV diameter is normal with adequate myocardial function. LV wall thicknesses are normal.

Left atrium: The left atrium is normal.

Mitral valve: The mitral valve is normal with no prolapse into the left atrial lumen. No mitral regurgitation.

Aortic valve/Aorta: The aortic valve appears trileaflet. Mildly elevated aortic outflow velocity. A mild sub-aortic narrowing can be seen at the level of the LVOT. Trivial aortic insufficiency.

Right ventricle: Normal right ventricular diameter and morphology indicating no overt evidence of pulmonary arterial hypertension.

Right atrium: Normal RA dimension.

Tricuspid valve: The tricuspid valve appears normal with no tricuspid regurgitation.

Pulmonic valve/Pulmonary artery: The pulmonic valve is normal in morphology and mobility. Trivial pulmonic insufficiency. Normal RVOT velocity; laminar flow.

Pericardium/other: No pericardial or pleural effusion noted. No obvious cardiac masses.

Heart rhythm: ECG reveals a sinus rhythm with an average HR of 80bpm.

2-Dimensional Measurements

Ao diam (cm)	2.2
LA diam (cm)	2.8
LA:Ao (Swe)	1.3
IVS thickness (cm)	1.0
LVID diastole (cm)	3.8
PW thickness (cm)	1.0
LVID systole (cm)	2.4
FS (%)	36

Doppler Measurements

PV Vmax (m/s)	0.9
AoV Vmax (m/s)	2.4
MR Vmax (m/s)	NA
TR Vmax (m/s)	NA
TR PG (mmHg)	NA

INTERPRETATION OF THE FINDINGS

The cause of the murmur is mild subaortic stenosis (SAS) causing an elevated blood flow velocity through the LVOT and aortic valve. The peak gradient seen here is consistent with a mild abnormality and the LV appears largely normal with no evidence of pressure overload. Trivial AI is noted, and lifelong blood pressure monitoring is advised. No additional issues are identified in this study.

Typically, the prognosis with mild SAS is good, with most dogs able to live a normal lifespan free of complication. Serial echocardiography is recommended lifelong to continue assessment for progression and risk for complication.

RECOMMENDATIONS

- In an asymptomatic dog with only mild stenosis, no cardiac medications are clearly indicated.
- Avoid nontraditional diets lifelong in this predisposed breed.



PATIENT

Mosley Andrukonis

SPECIES

Canine

BREED

Golden Retriever

SEX

Male Neutered

AGE

2 years

WEIGHT

72.6lbs

INTERPRETED BY

Maggie Machen Lamy, DVM
DACVIM (Cardiology)

IMAGING PERFORMED BY

Pamela Harrigan, RDCS

HOSPITAL NAME

Mass Veterinary Services

REFERRING VET

Dr. Masloski

INVOICE

28855

DATE

2/8/23

- Monitor for development of labored breathing, exercise intolerance or collapse episodes, as SAS patients are more predisposed to development of arrhythmias than to CHF.
- Mild exercise restriction is advised lifelong.
- If needed, anesthetic risk is mildly elevated. Avoid heart rate stimulating drugs such as atropine or glycopyrrolate unless clinically indicated. Avoid ketamine and acepromazine due to peripheral vascular effects. Mild IV fluid restriction is advised. Recommend prophylactic antibiotics prior to and during any orthopedic or dental procedure in the future given predisposition to endocarditis.

PLAN

- Recommend recheck echocardiogram in 1 year to screen for progression, sooner if any clinical signs arise.

IMAGES



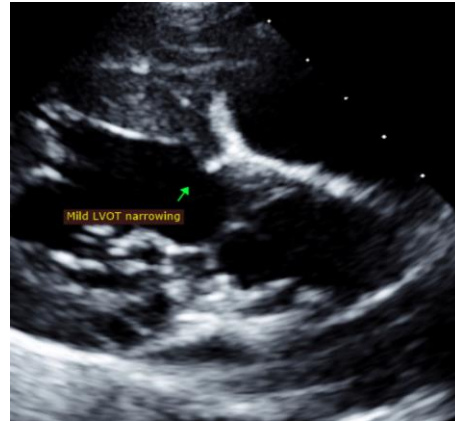

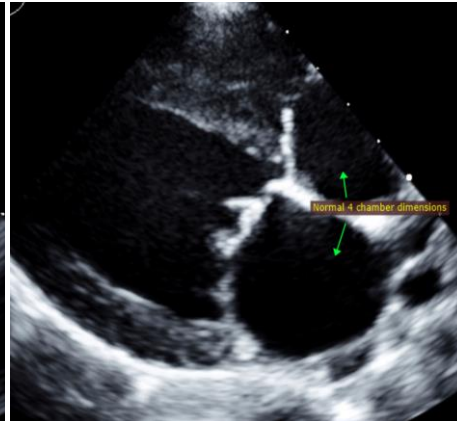

The information and recommendations provided are based on the images presented by the referring veterinarian. No evaluation can be communicated regarding pathology that was not visible in the image/video clips provided.

Thank you for this referral. This report was generated using transcription software, and minor dictation errors may be present. If the clinical or image interpretation does not parallel your findings or if I can be of any further assistance, please contact me.

Maggie Machen Lamy, DVM
Diplomate of the American College of Veterinary Internal Medicine (Cardiology)
info@sonopath.com

Echocardiogram performed by: Pamela Harrigan, RDCS
Pet Animal Ultrasound Service (4paus.com)